

Dr. RITA FISHEL - E.M.G.

Doctor's Offices

3 Shprinzak Str. Tel-Aviv 64738

Phone: 03-6963533 Fax: 03-6963554

Name VESNA STEVANOVIC
ID 326999257
Sex Female
Age 59
Techn.
Physician
Diagnosis

Height 160
Birth date 14-06-66
Report date 04-01-26
Invest. date 04-01-26
Invest. nr 00067362

Conclusion : VERY SLOW DISTAL MOTOR DELAY OF LEFT MEDIAN NERVE AND ABSENT SENSORY RESPONSE
SLOW DISTAL MOTOR AND SENSORY DELAY OF RT MEDIAN NERVE
THIS FINDINGS SUGGEST:
BILATERAL C T S (MOTOR AND SENSORY)-LEFT,SEVERE>RT

ד"ר ריטה פישל
שיקום ורפואה פונקציונלית
מ.ר. 10207.7
8049

MOTOR NERVES:

	Lat SD [ms]	Amp SD [mV]	CV SD [m/s]	Amp% SD [%]	F-M SD [ms]
Right Medianus					
Wrist - APB	5.7 6.2	0.6 -2.9			26.2 3.8
Ab Elb - Wrist	9.8	1.2	48.8 -1.7	90 8.5	
Left Medianus					
Wrist - APB	6.3 8.0	3.3 -2.0			19.0 -2.9
Ab Elb - Wrist	9.3	3.1	60.0 1.6	-4 0.4	
Right Ulnaris					
Wrist - ADM	3.6 1.6	6.2 -2.1			28.5 5.1
Be Elb - Wrist	5.8	2.0	59.1	-68	
Ab Elb - Be Elb	8.6	0.4	42.9	-80	

SENSORY NERVES:

	Lat SD [ms]	Amp SD [uV]	CV SD [m/s]	Amp% SD [%]
Right Medianus				
Dig II - Wrist	4.4 3.3	37		
Left Medianus				
Dig II - Wrist	---	---		
Right Ulnaris				
Dig V - Wrist	3.2 1.2	21		

MOTOR NERVES:

Medianus

Wrist - APB

Ab Elb - Wrist

Ulnaris

Wrist - ADM



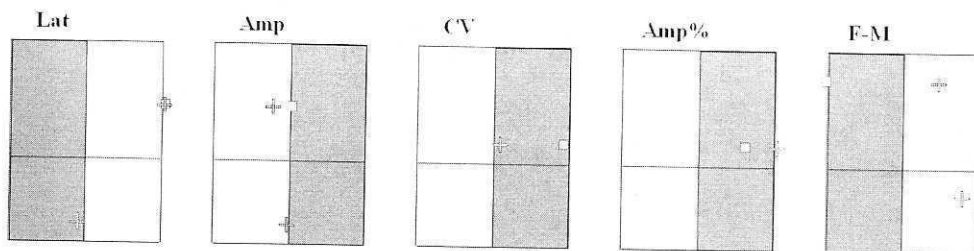

SENSORY NERVES:

Medianus

Dig II - Wrist

Ulnaris

Dig V - Wrist



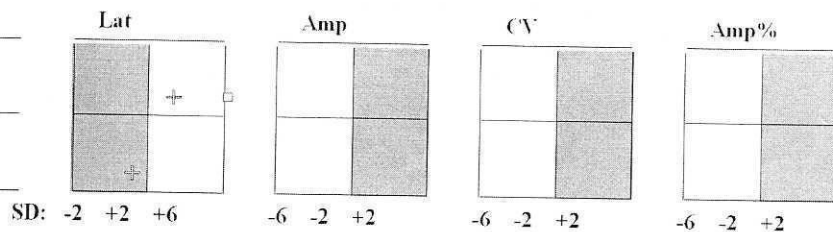

SD: -2 +2 +6 -6 -2 +2 -6 -2 +2 -6 -2 +2

■ Normal area □ Left ⊕ Right